موضوع الدرس : ..... اليـوم : .....

التـاريـخ : / / ٢٠ م المـوافـق : / / ١٤ هـ

جامعة 21 سبتمبر للعلوم الطبية والتطبيقية

كلية / الطب البشري

الدفعة / الاولى

المجموعة / B3

القسم / العيون (عملي)

تقديم محاضرة / Uveal tract (عملي)

للدكتور / محمد شلفيط

تقديم وإعداد / محمد صالح العضلعي

D.T.H

الممسوحة ضوئيا بـ CamScanner

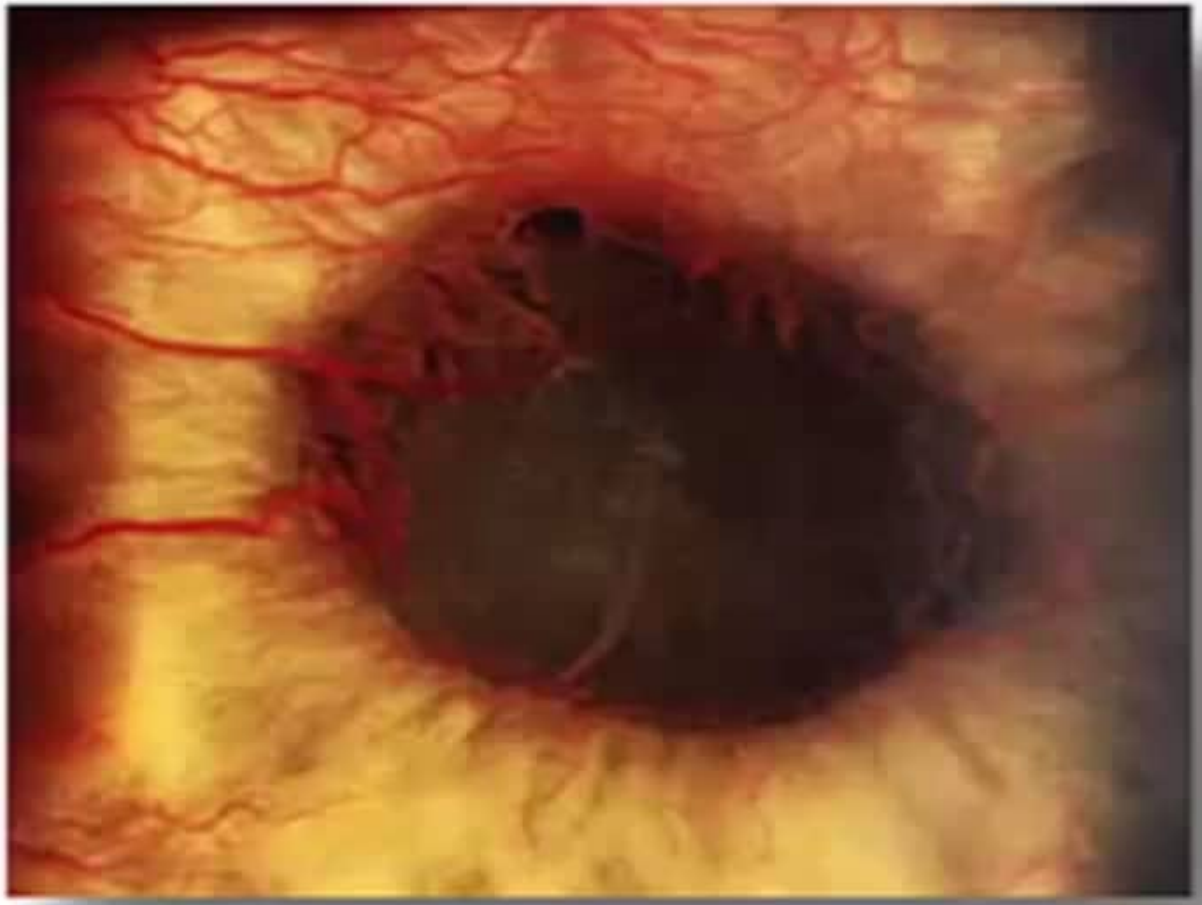

1

- What you call this condition ?
- Mention (3) etiological factors?

الممسوحة ضوئيا بـ CamScanner

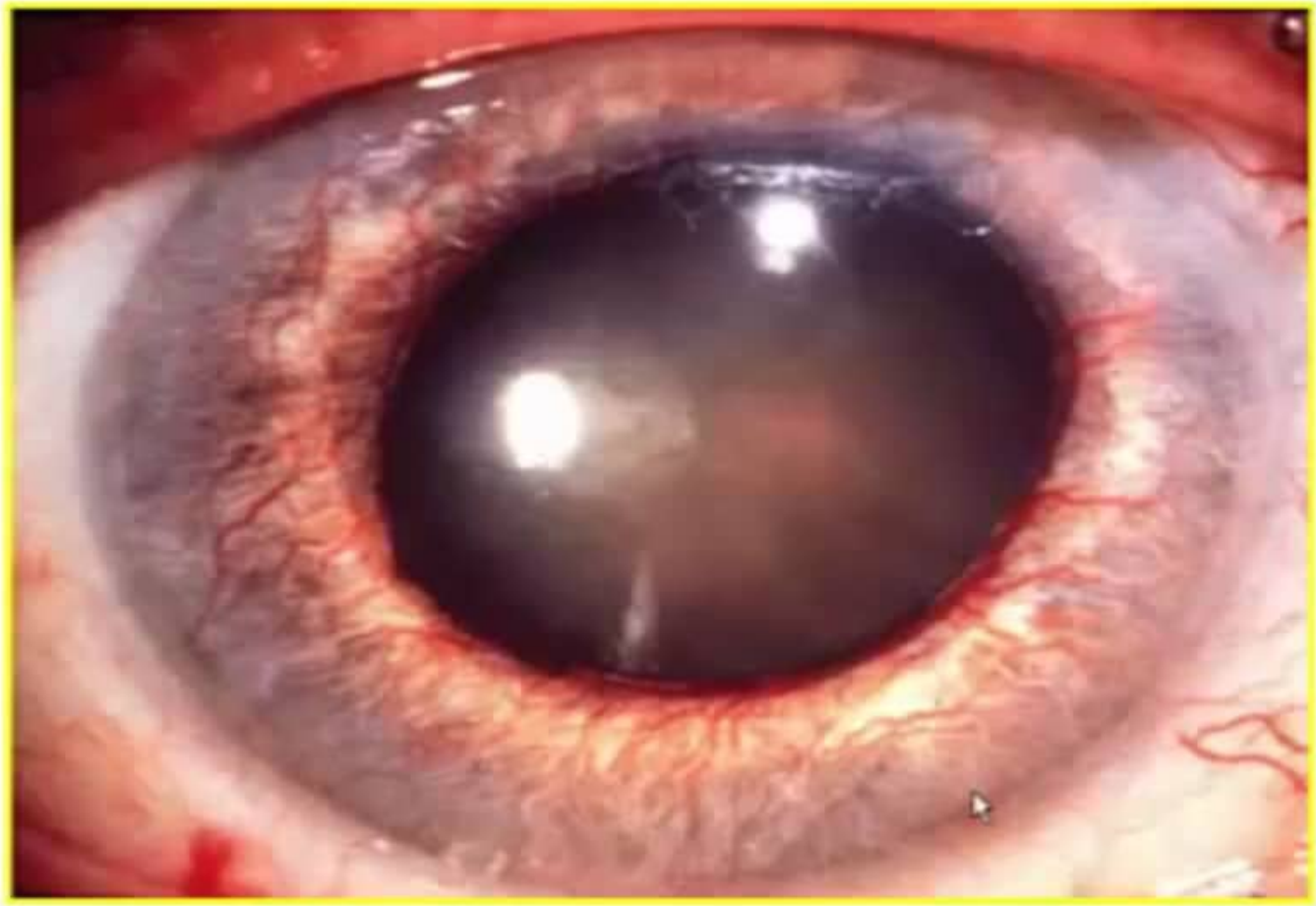

الممسوحة ضوئيا بـ CamScanner

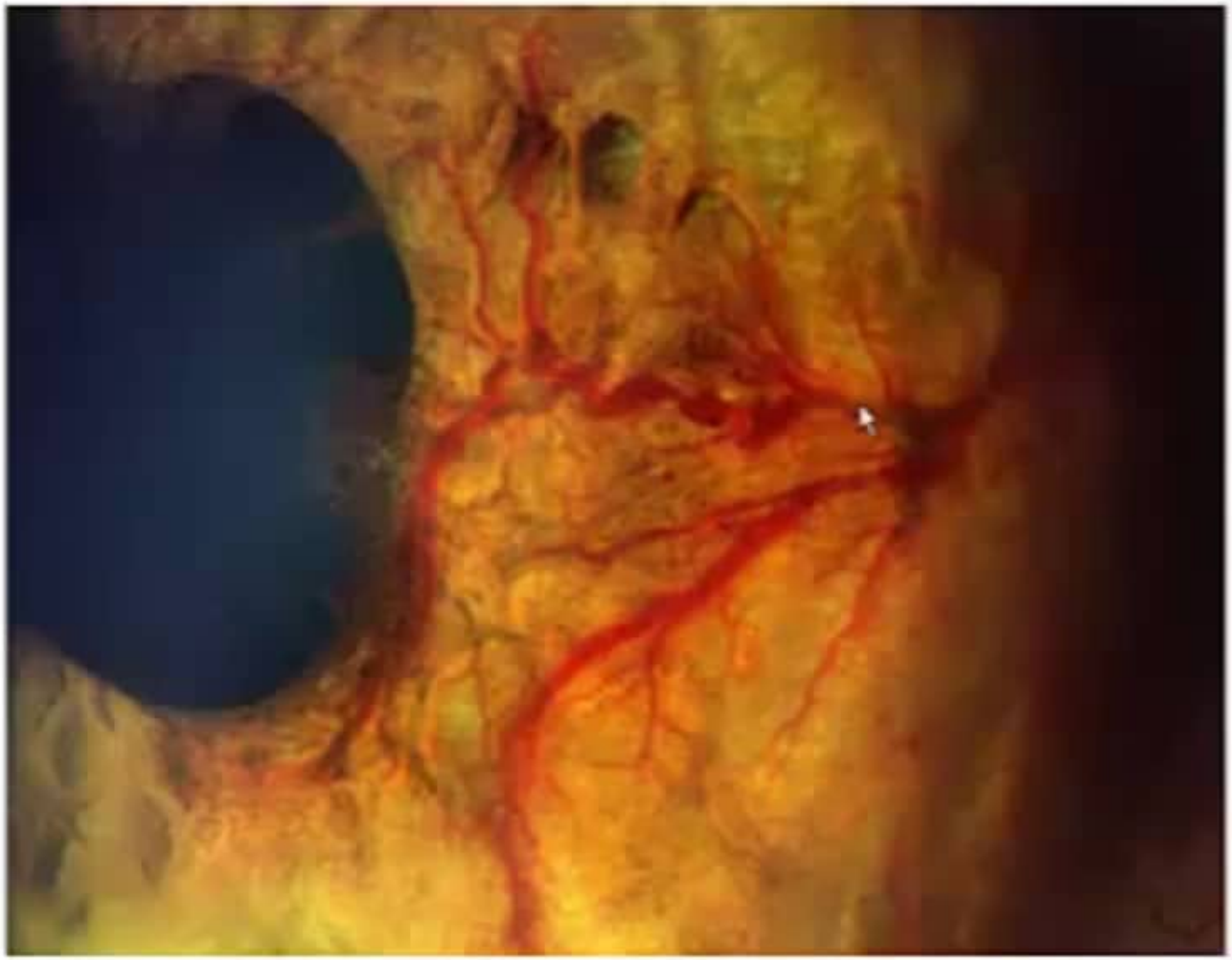

الممسوحة ضوئيا بـ CamScanner

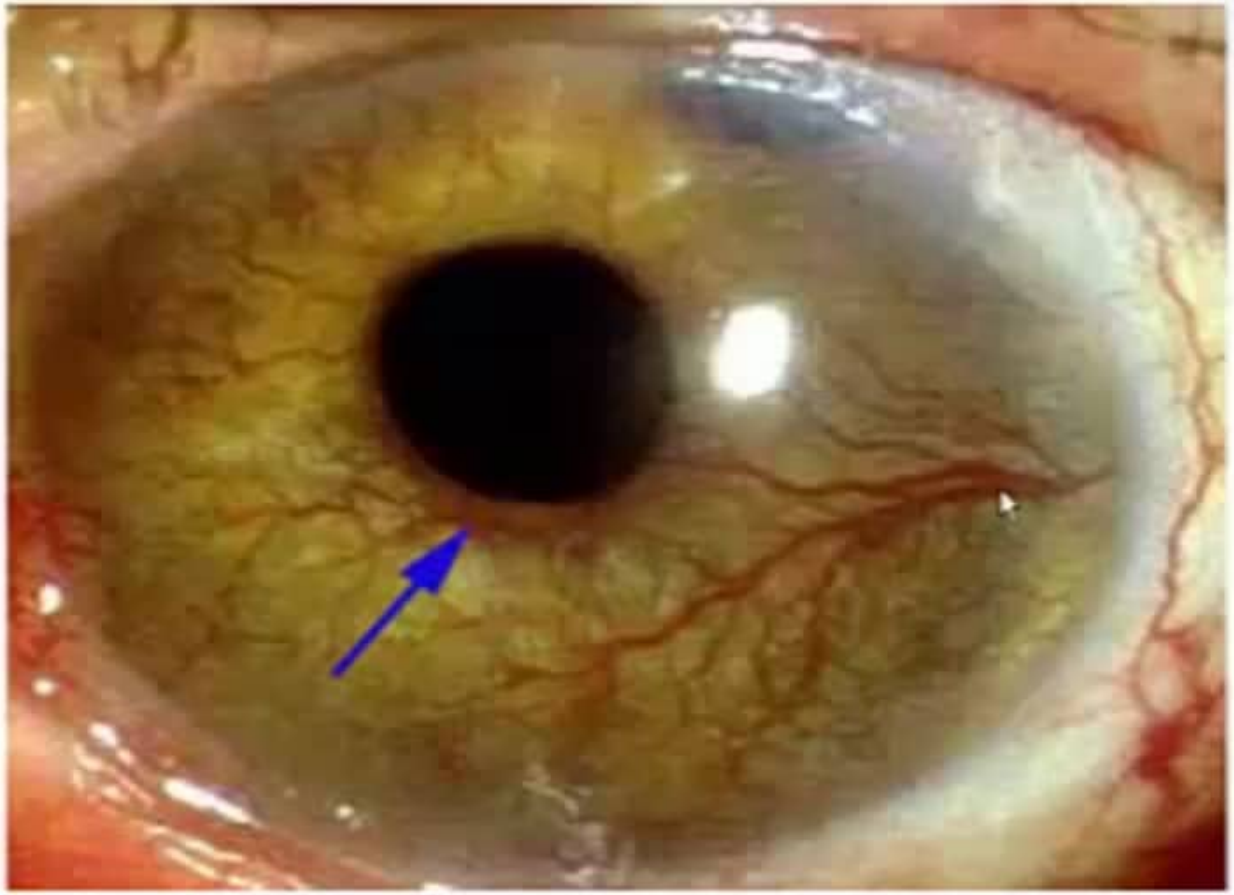

2

- What is your diagnosis ?
- What complication is seen in this condition?

الممسوحة ضوئيا بـ CamScanner

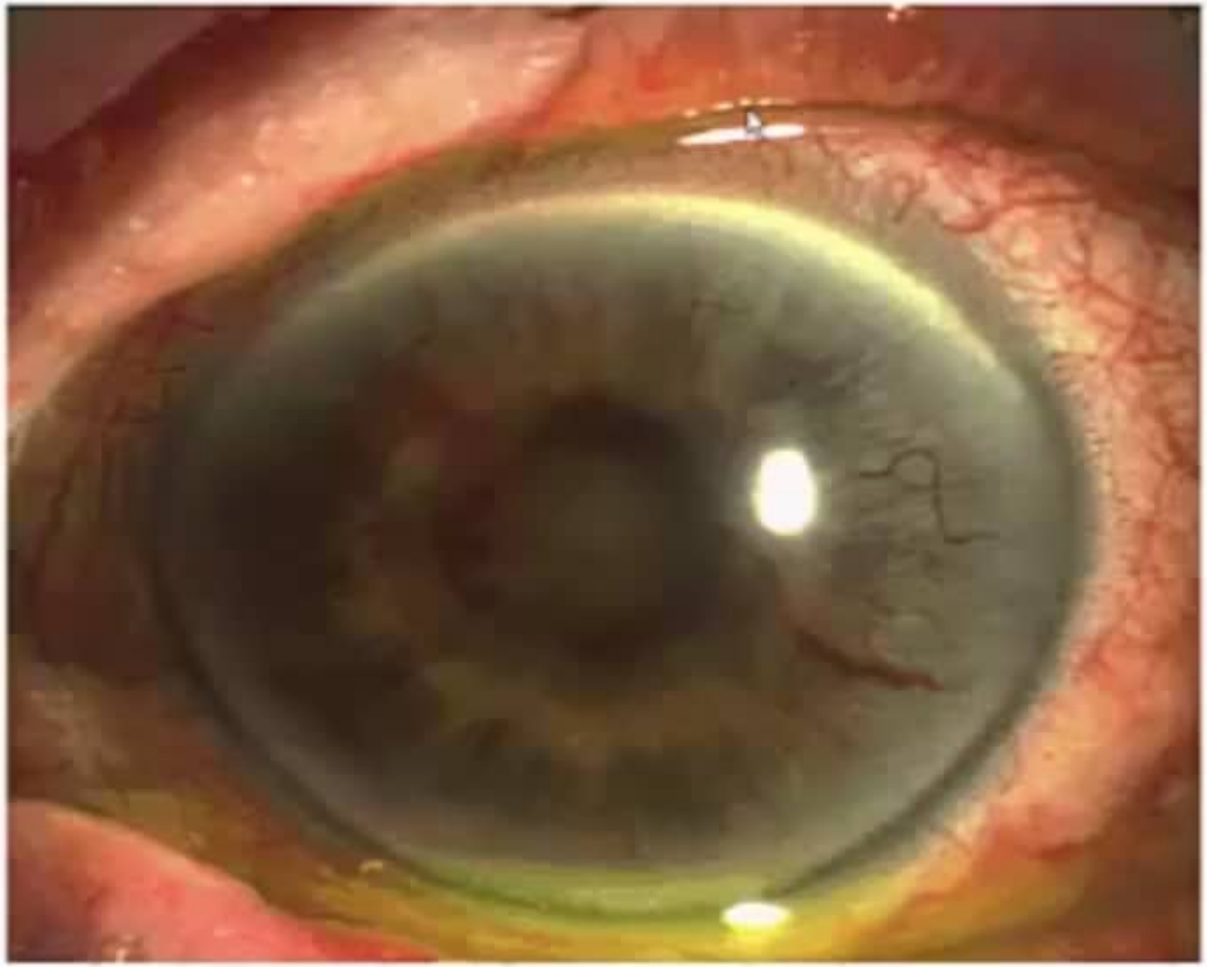

3

- What are the abnormalities seen?
- Mention 2 important causes.

الممسوحة ضوئيا بـ CamScanner

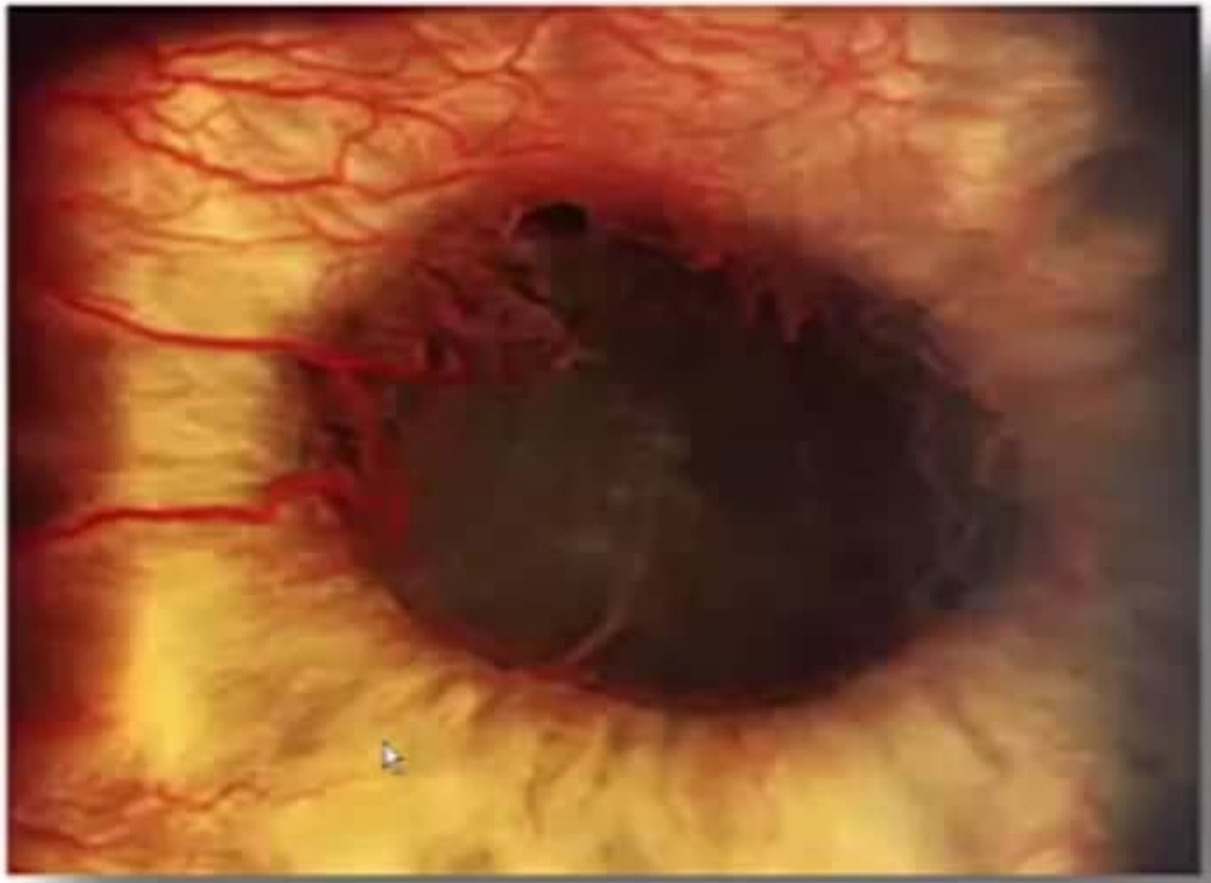

4

❖Rubeosis iridis may lead to…….. glaucoma

الممسوحة ضوئيا بـ CamScanner

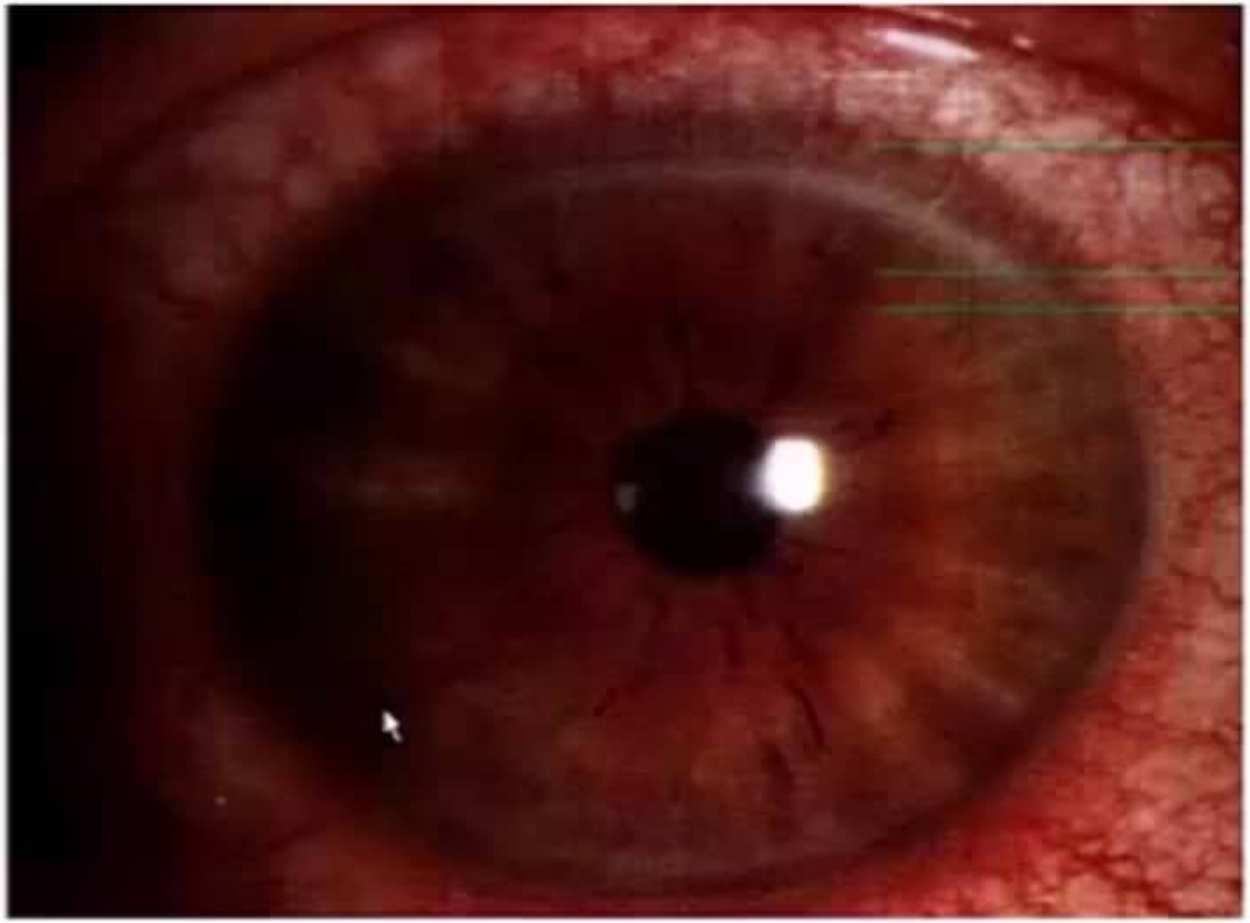

5

❖What are the sings of anterior uveitis ?

الممسوحة ضوئيا بـ CamScanner

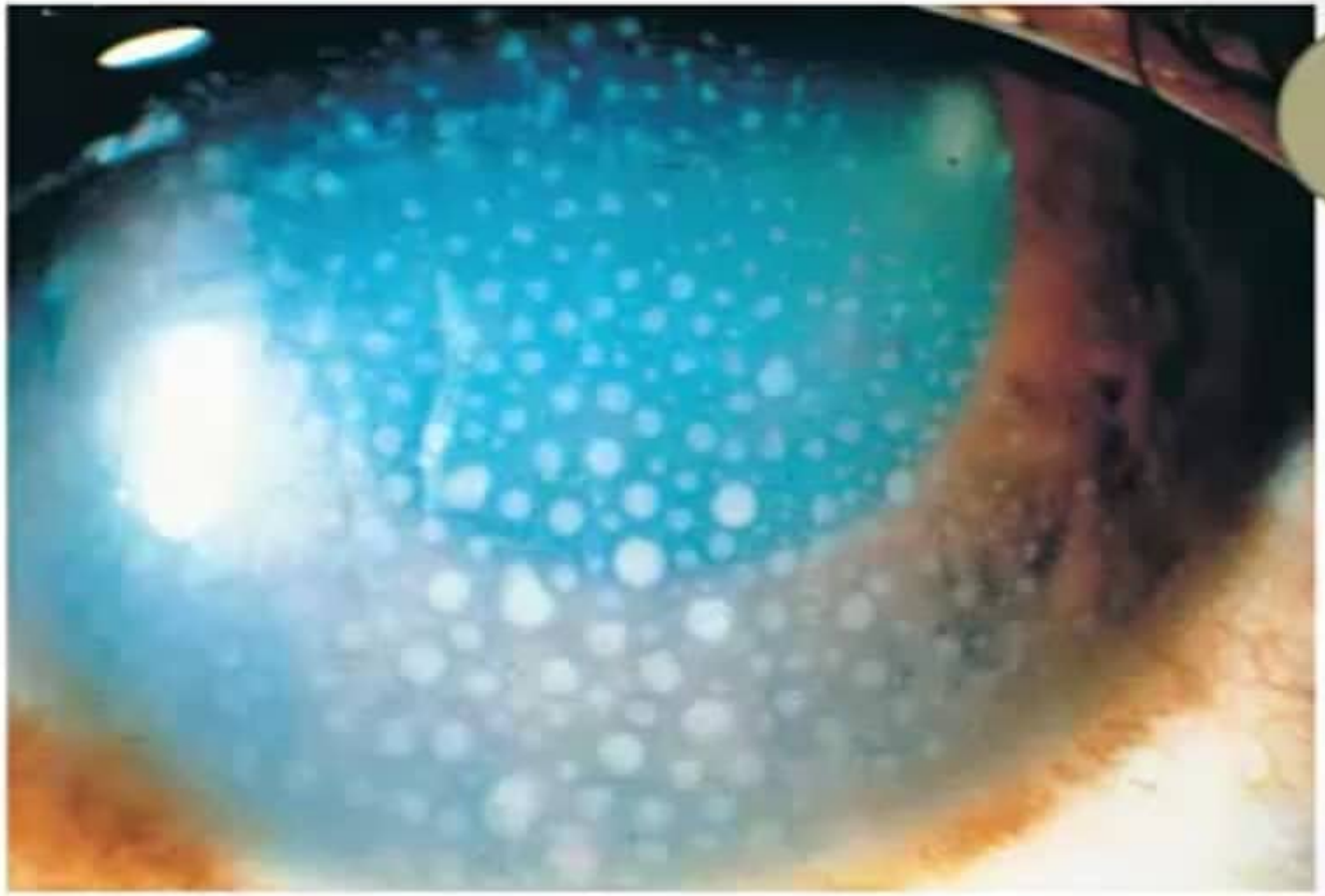

6

- What is the most probable diagnosis?
- Mention lines of treatment?

الممسوحة ضوئيا بـ CamScanner

- What is your diagnosis ?
- Mention the ttt briefly ?

الممسوحة ضوئيا بـ CamScanner

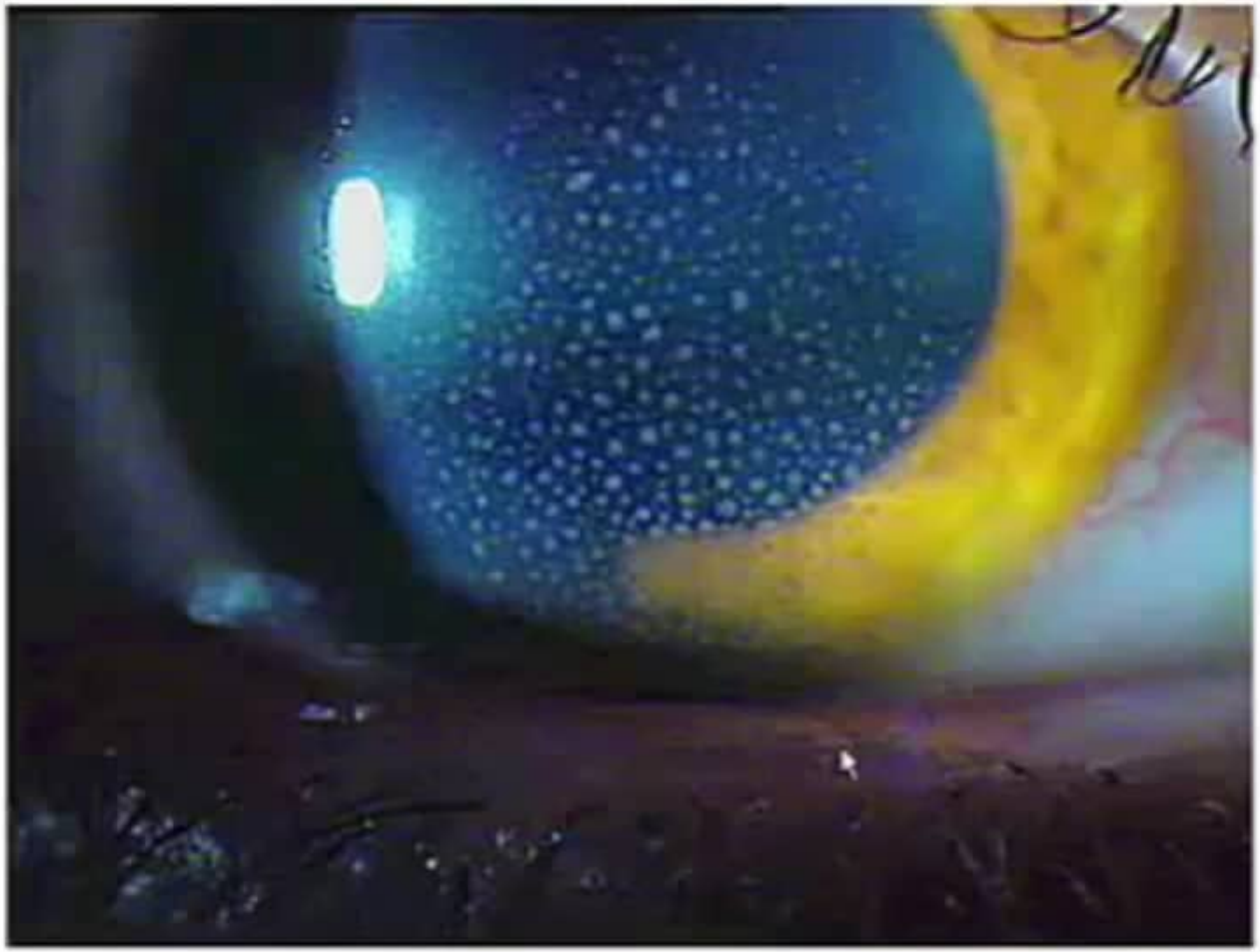

- What is your diagnosis ?
- Mention the ttt briefly ?

الممسوحة ضوئيا بـ CamScanner

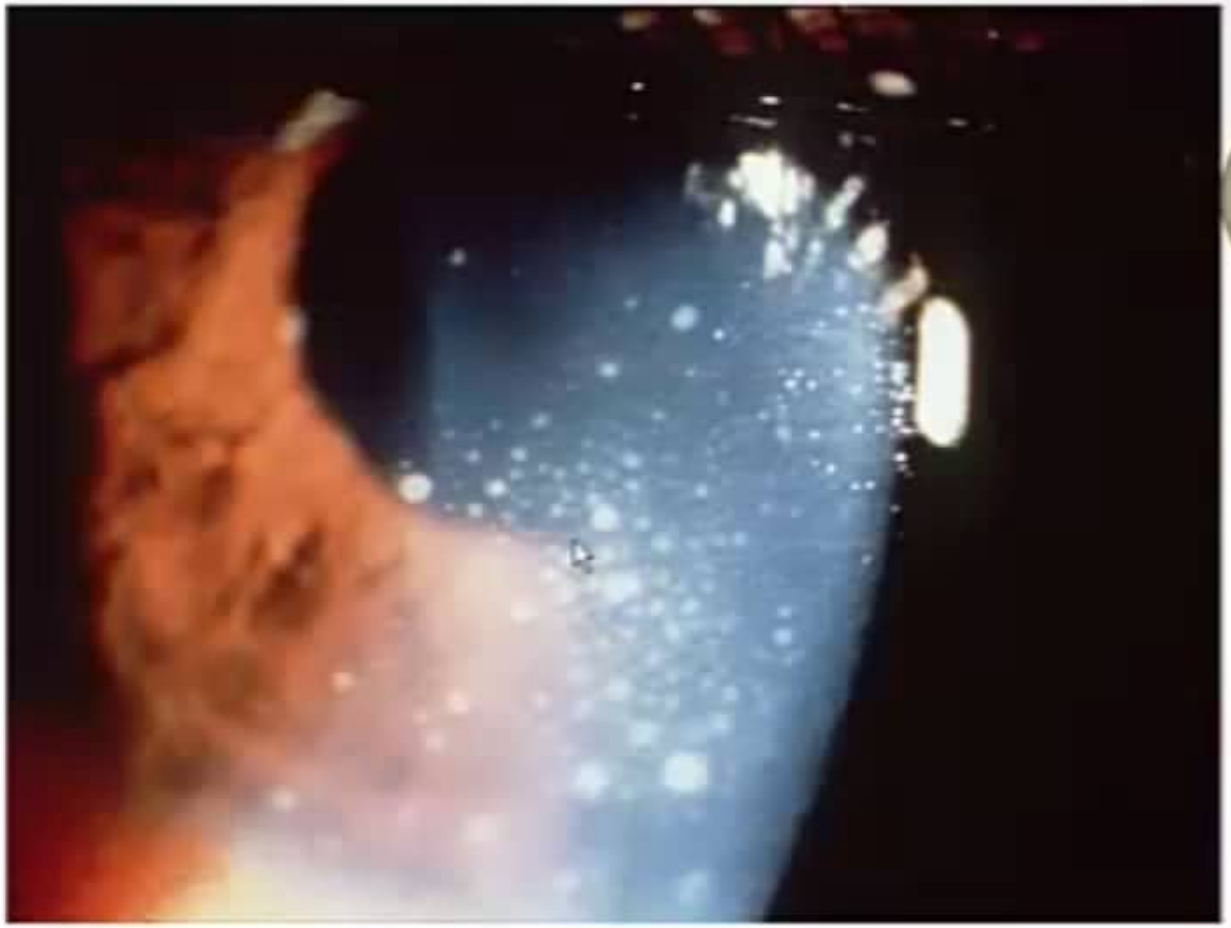

9

- What is your diagnosis ?
- Mention the ttt briefly ?

الممسوحة ضوئيا بـ CamScanner

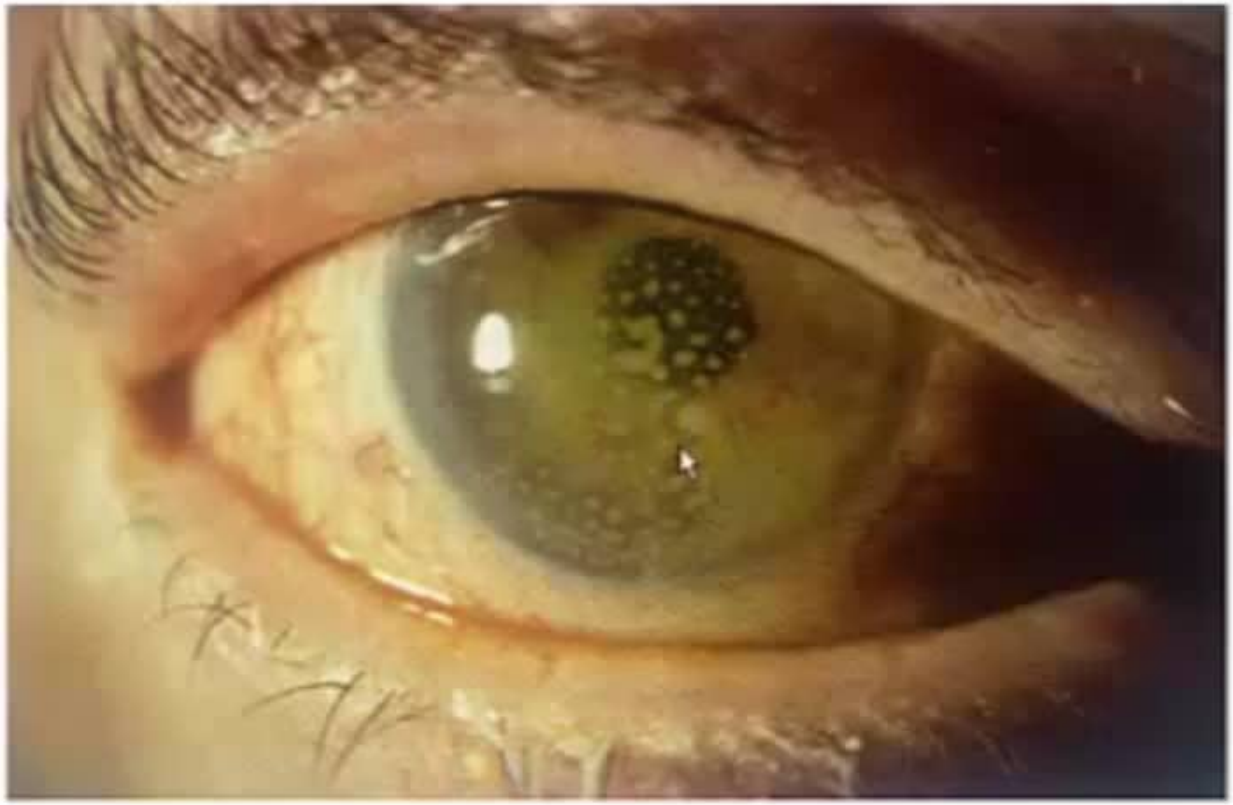

10

- What is this abnormality?
- Mention 2 causes?

الممسوحة ضوئيا بـ CamScanner

11

❖Anterior uveitis if not treated probably may lead to sever complications, what are they ?

الممسوحة ضوئيا بـ CamScanner

12

- What is your main finding?
- Mention the most common cause?

الممسوحة ضوئيا بـ CamScanner

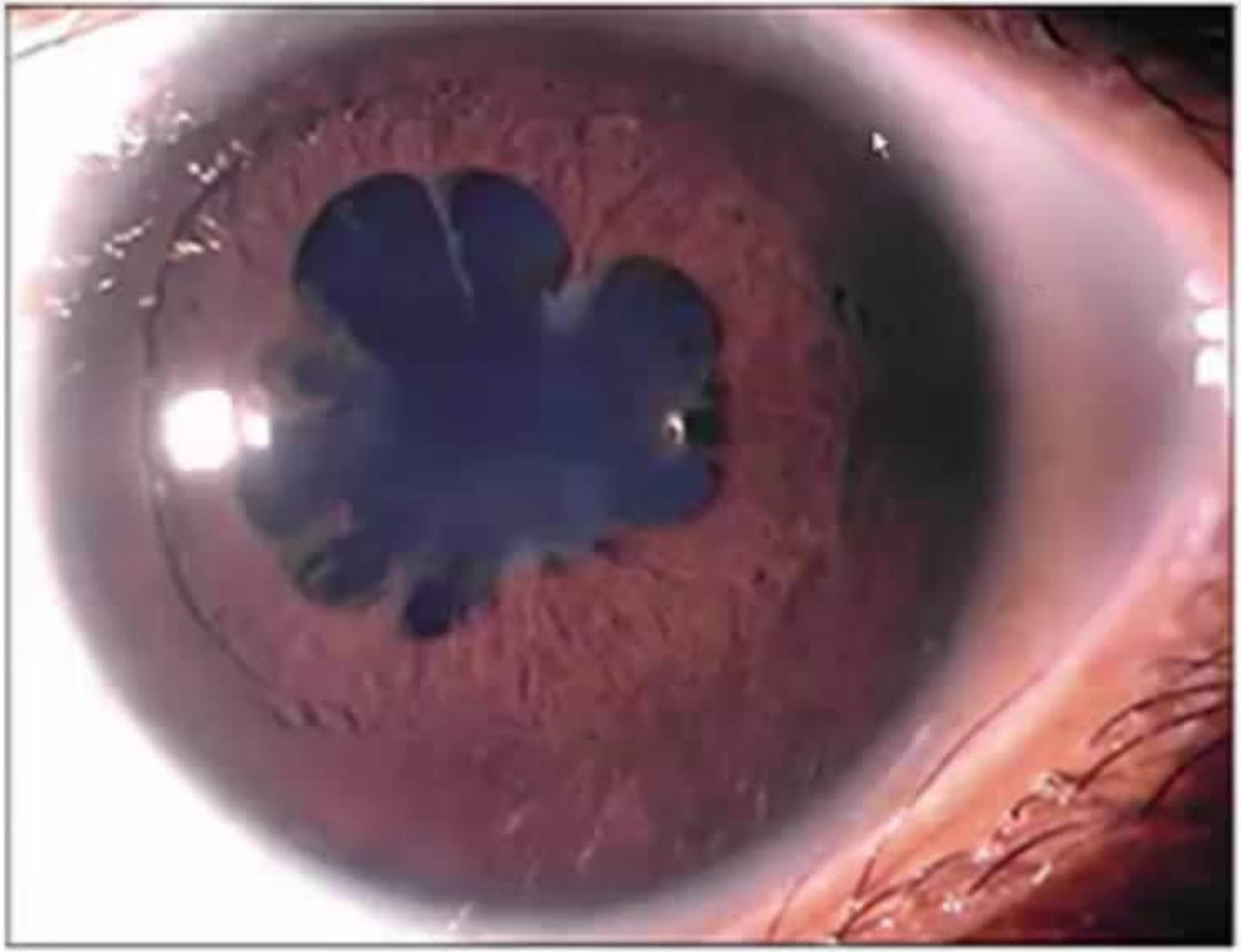

الممسوحة ضوئيا بـ CamScanner

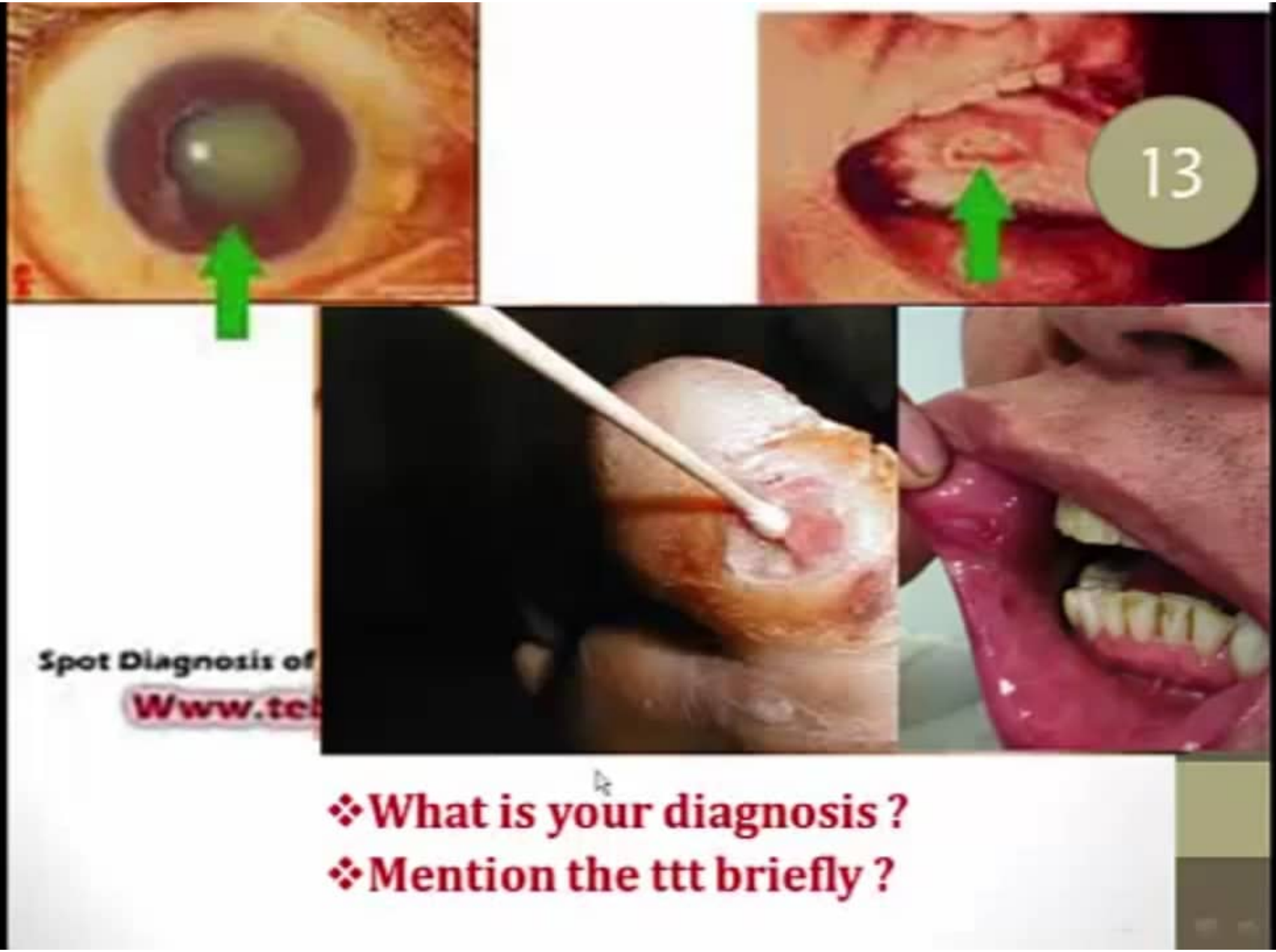

الممسوحة ضوئيا بـ CamScanner

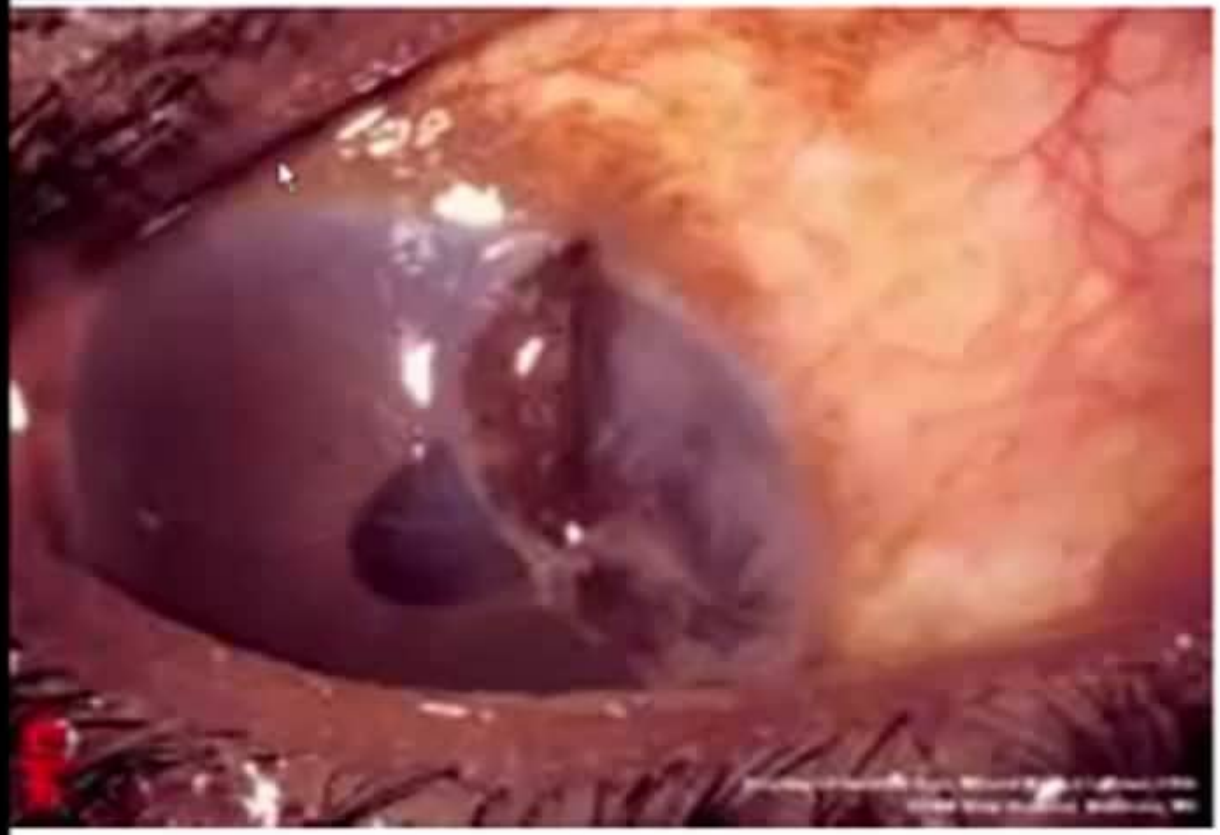

❖What is your definition of sympathetic Ophthalmia ?

الممسوحة ضوئيا بـ CamScanner

الممسوحة ضوئيا بـ CamScanner

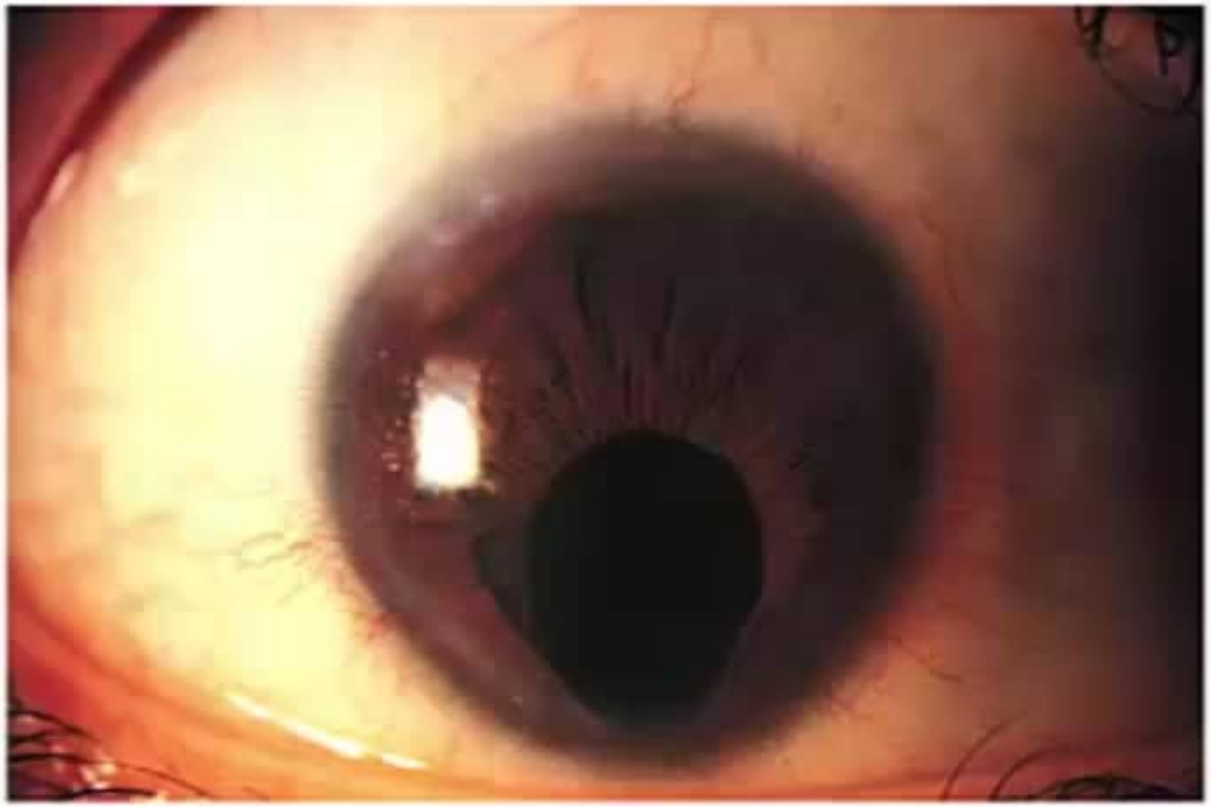

- This is .....
- We should exclude .....

الممسوحة ضوئيا بـ CamScanner

16

❖Aniridia means……

الممسوحة ضوئيا بـ CamScanner

الممسوحة ضوئيا بـ CamScanner

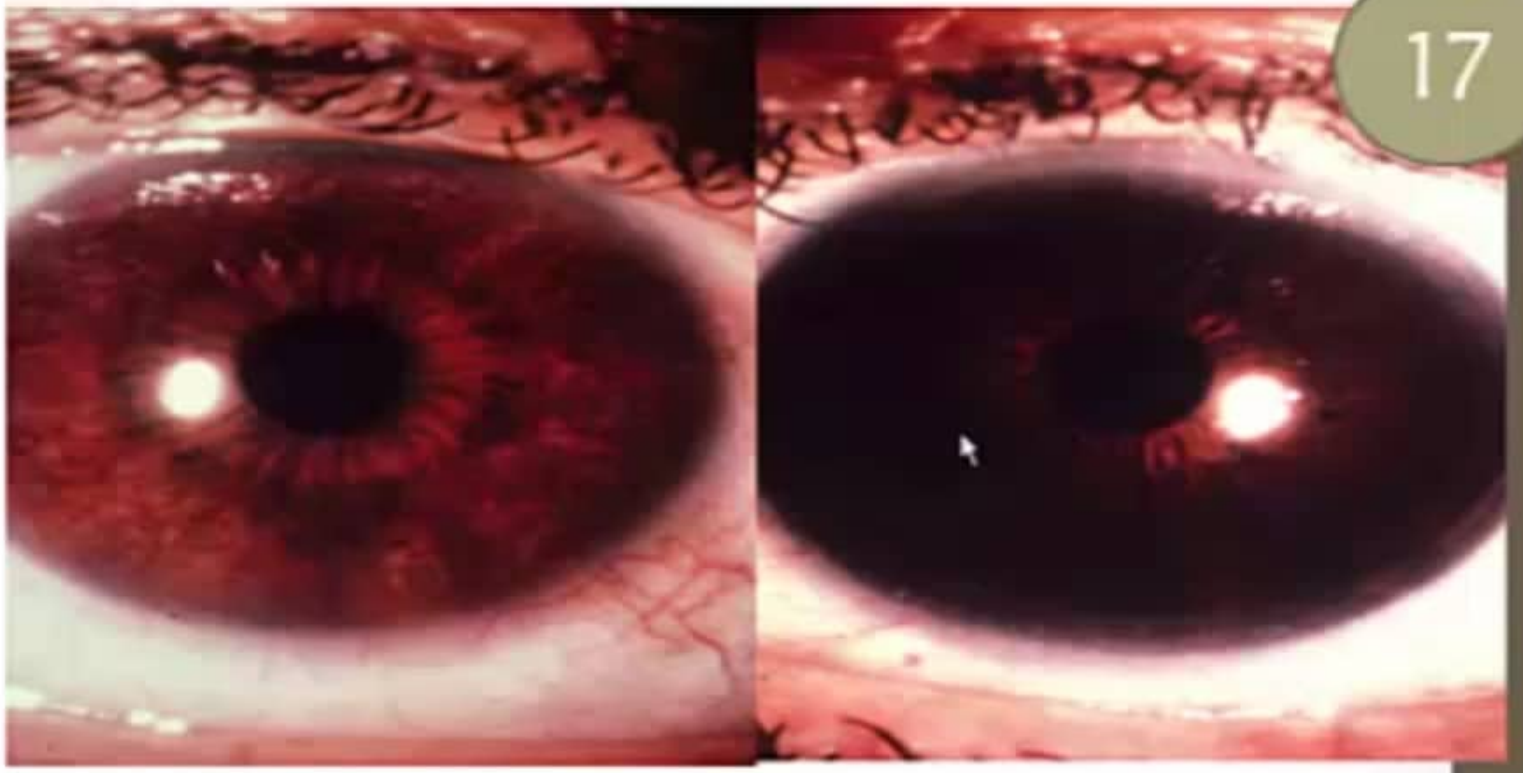

- What is the difference between two irises?
- What are the causes ?

الممسوحة ضوئيا بـ CamScanner

الممسوحة ضوئيا بـ CamScanner

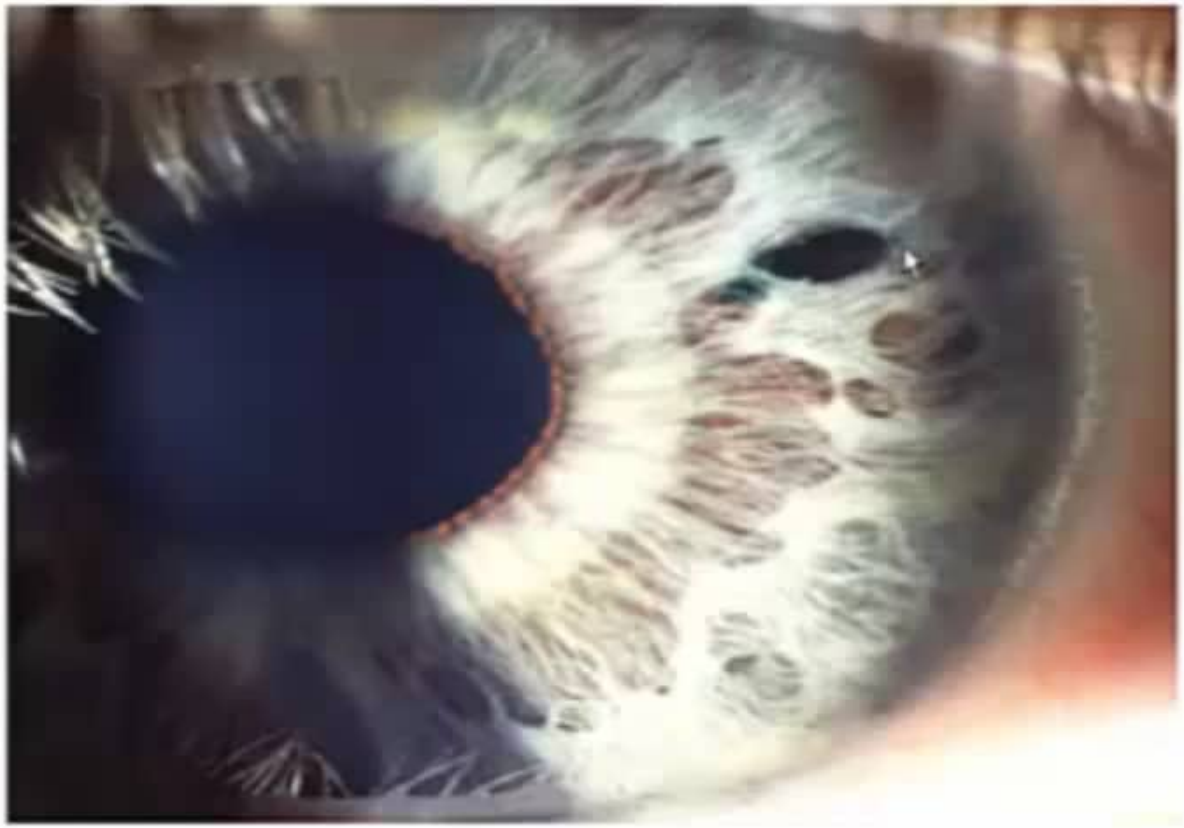

18

- What is your finding?
- Mention the indication?

الممسوحة ضوئيا بـ CamScanner

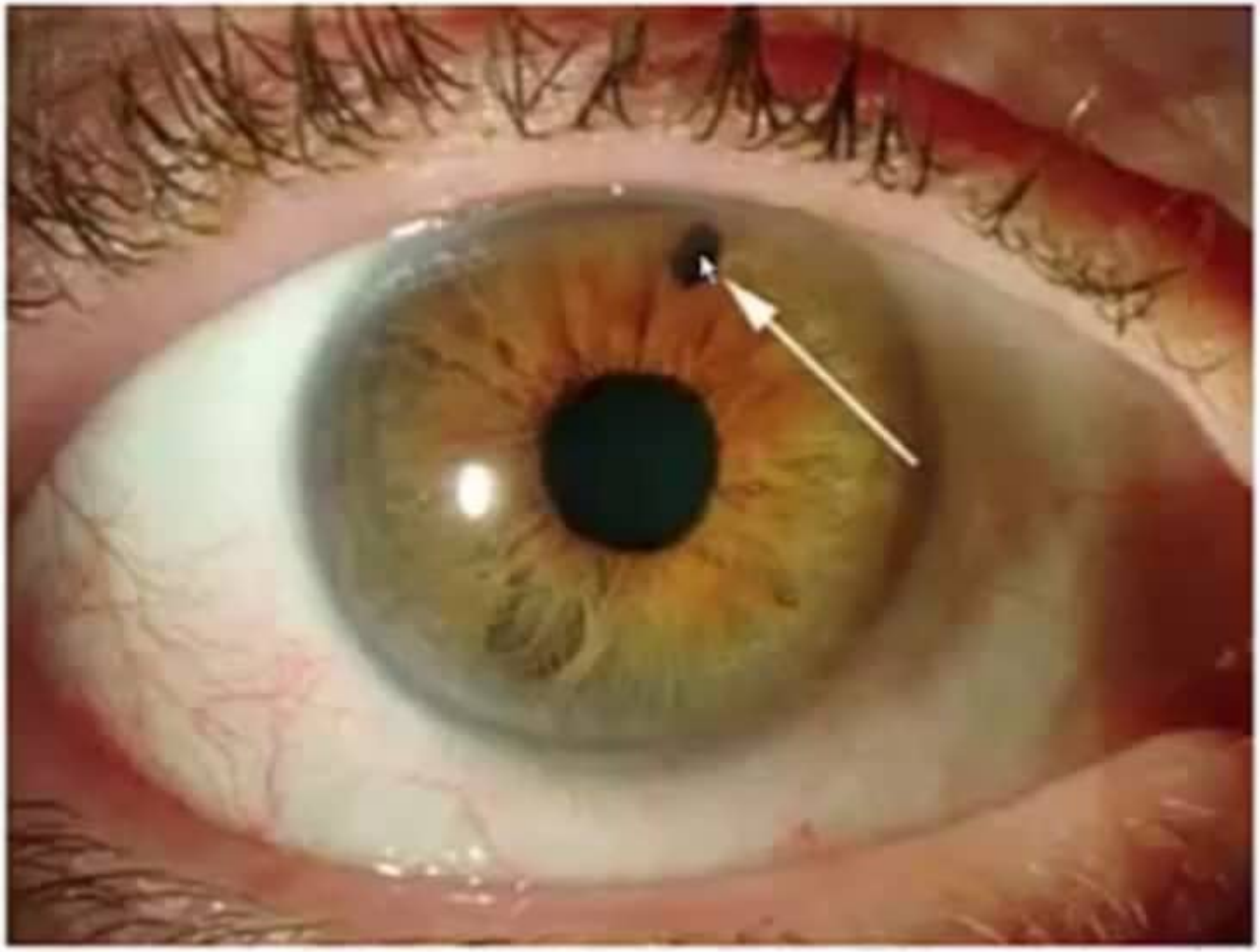

❖Which type of laser is used in this case ?

الممسوحة ضوئيا بـ CamScanner

20

Right eye

Left Eye

- Enumerate the findings in the right eye?
- What procedure was done for the left eye?

الممسوحة ضوئيا بـ CamScanner

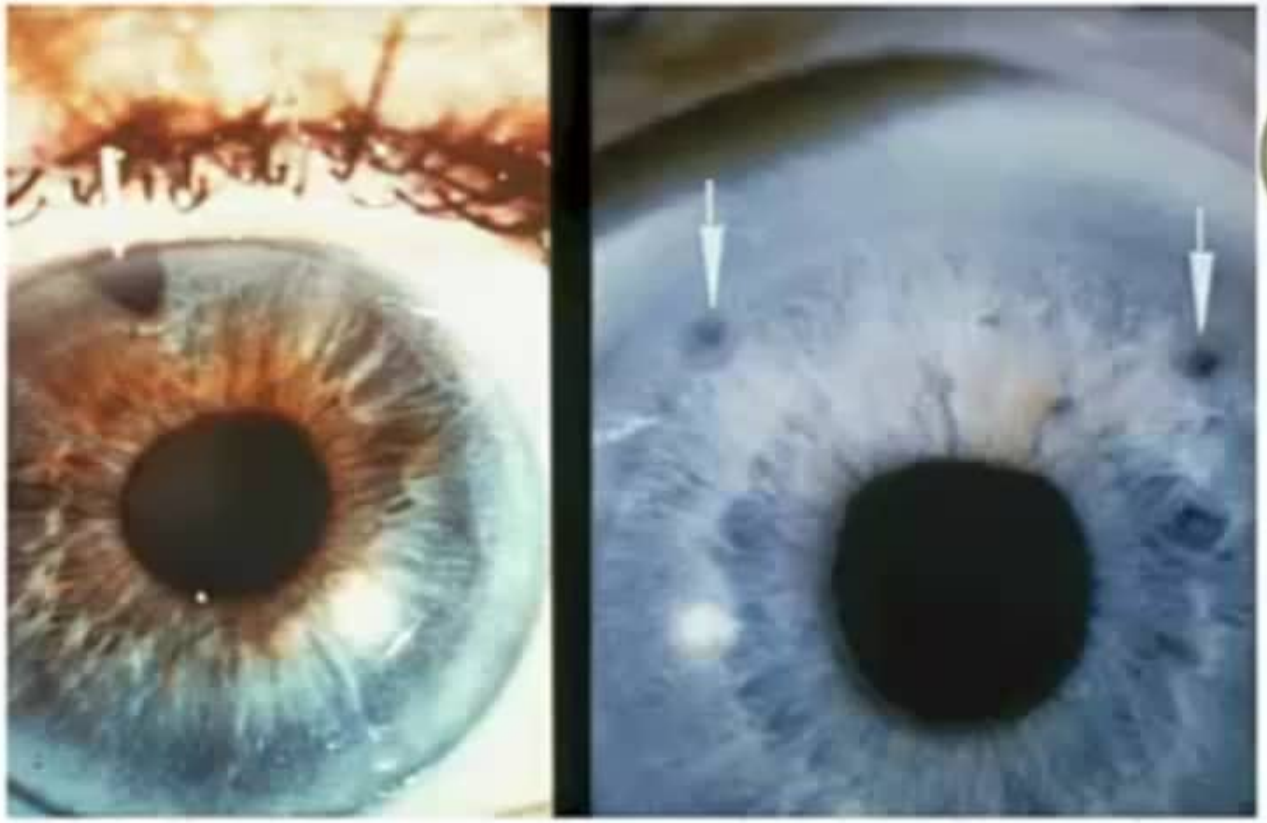

21

- What is the positive finding in this picture ?
- What is the normal depth of the anterior chamber ?

الممسوحة ضوئيا بـ CamScanner

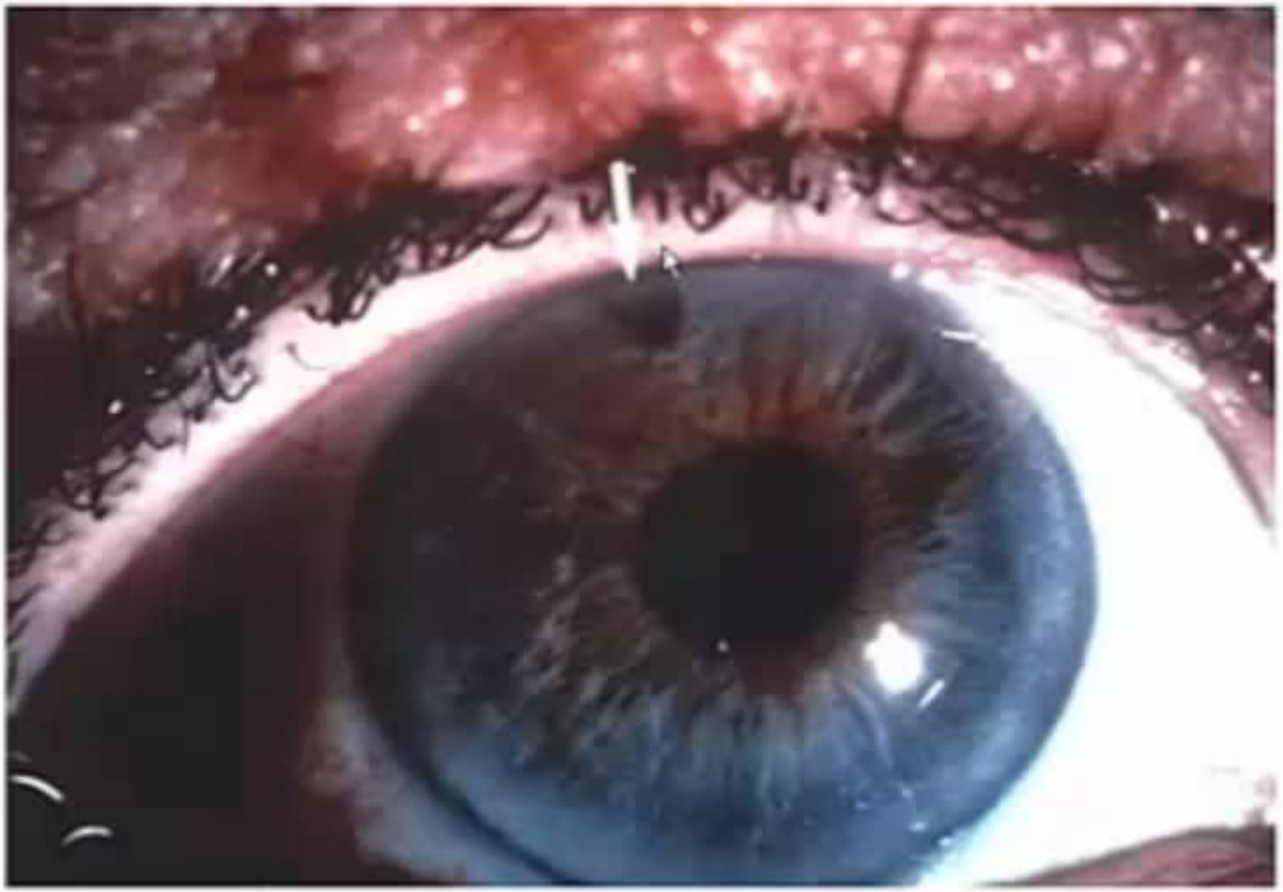

الممسوحة ضوئيا بـ CamScanner

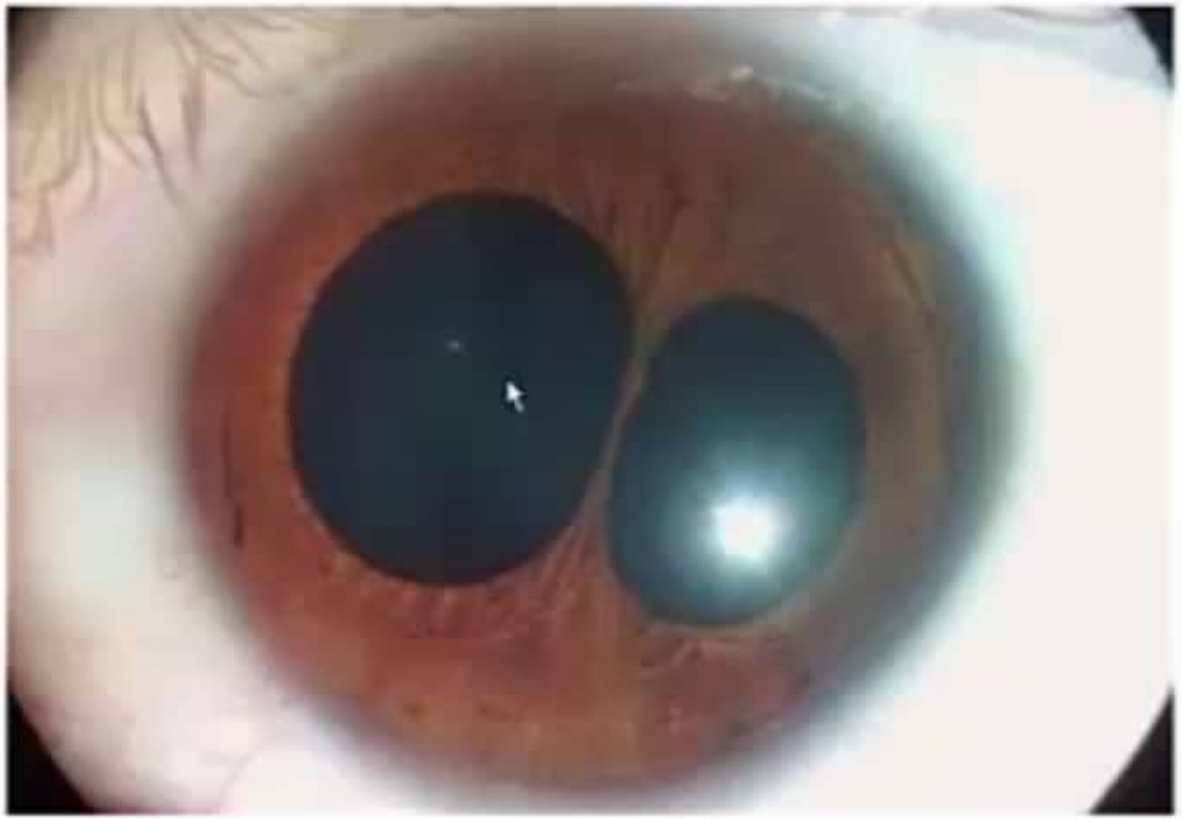

22

What is the diagnosis?
What is the main complain?

الممسوحة ضوئيا بـ CamScanner

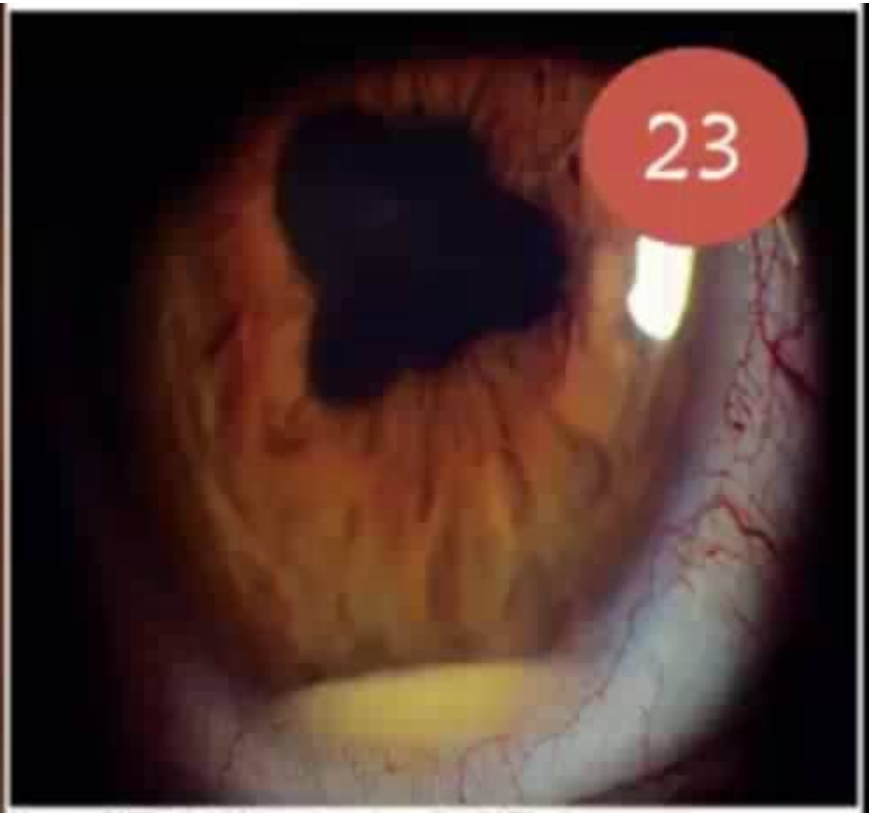

- What is your diagnosis ?
- Mention the ttt briefly ?

الممسوحة ضوئيا بـ CamScanner

24

- What are findings?
- What are causes?

الممسوحة ضوئيا بـ CamScanner

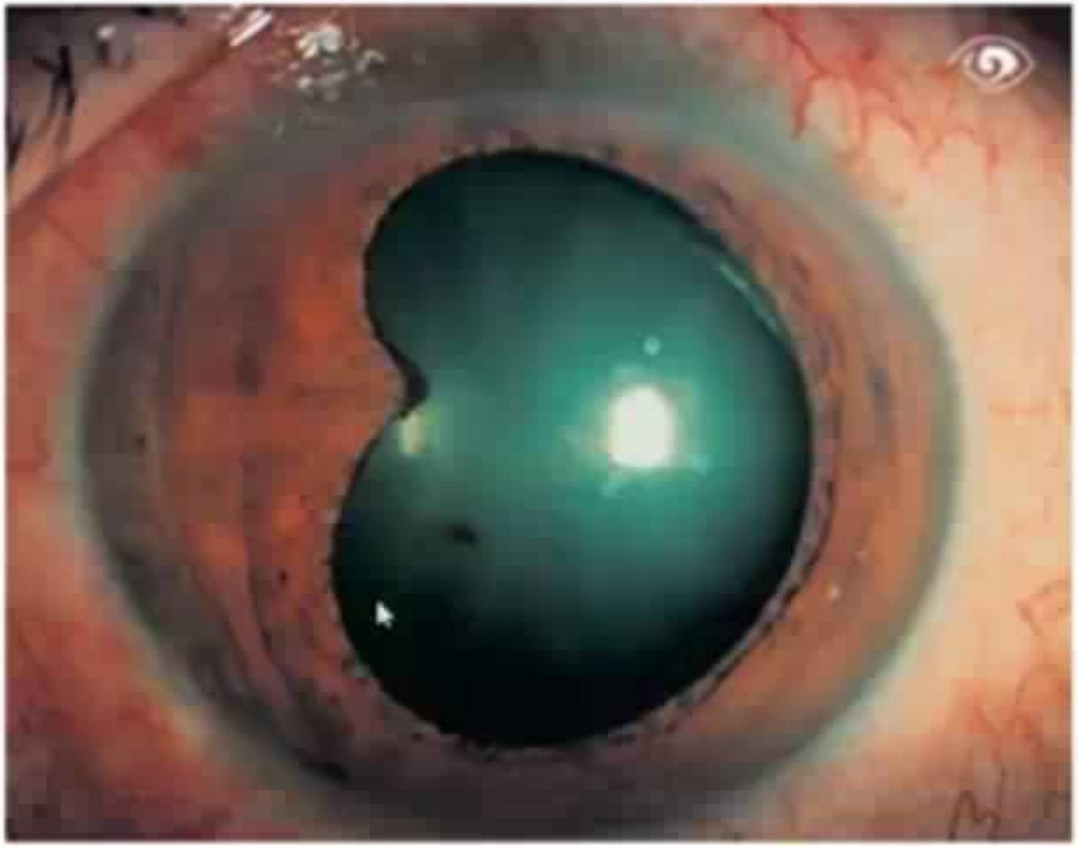

الممسوحة ضوئيا بـ CamScanner

- What is your diagnosis?
- What are positive findings?

الممسوحة ضوئيا بـ CamScanner

Fuch's heterochromic uveitis

الممسوحة ضوئيا بـ CamScanner

Iris Coloboma

الممسوحة ضوئيا بـ CamScanner

Iris Coloboma

الممسوحة ضوئيا بـ CamScanner

Iris Coloboma

الممسوحة ضوئيا بـ CamScanner

Peripheral iridotomy

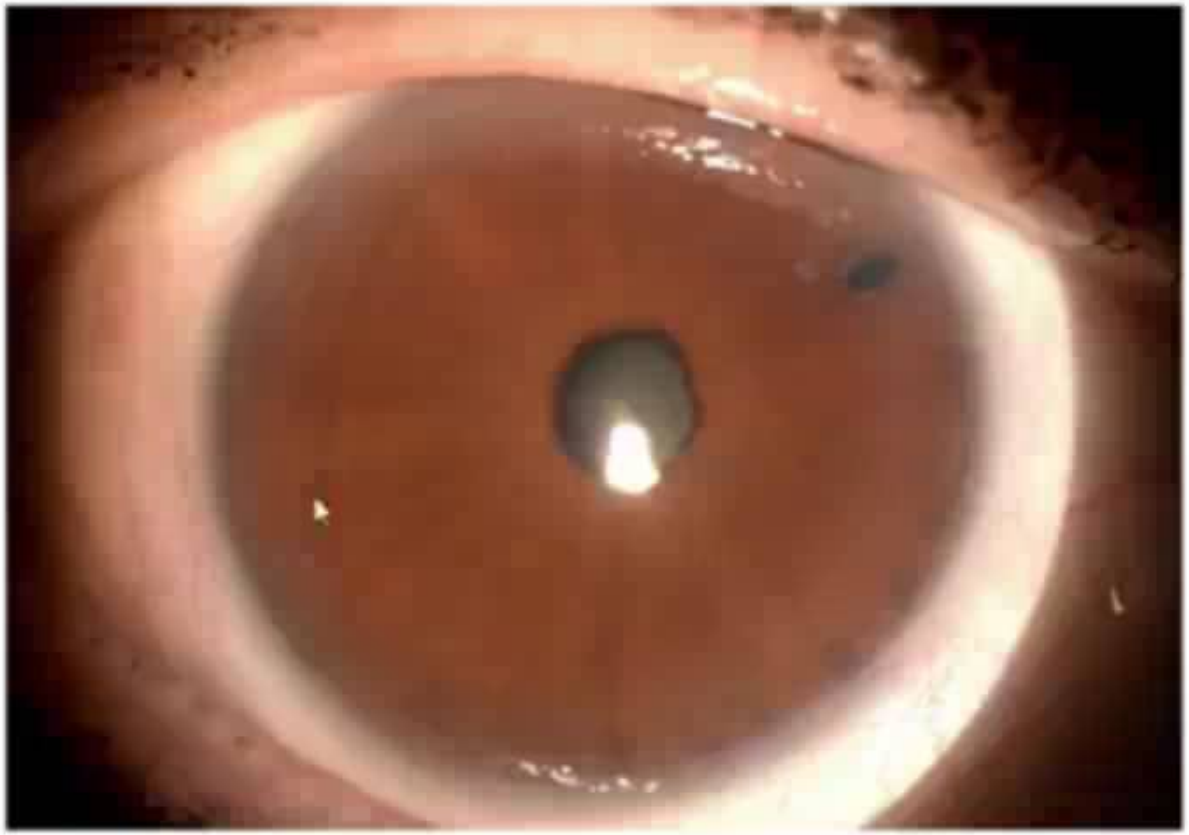

الممسوحة ضوئيا بـ CamScanner

Peripheral iridotomy

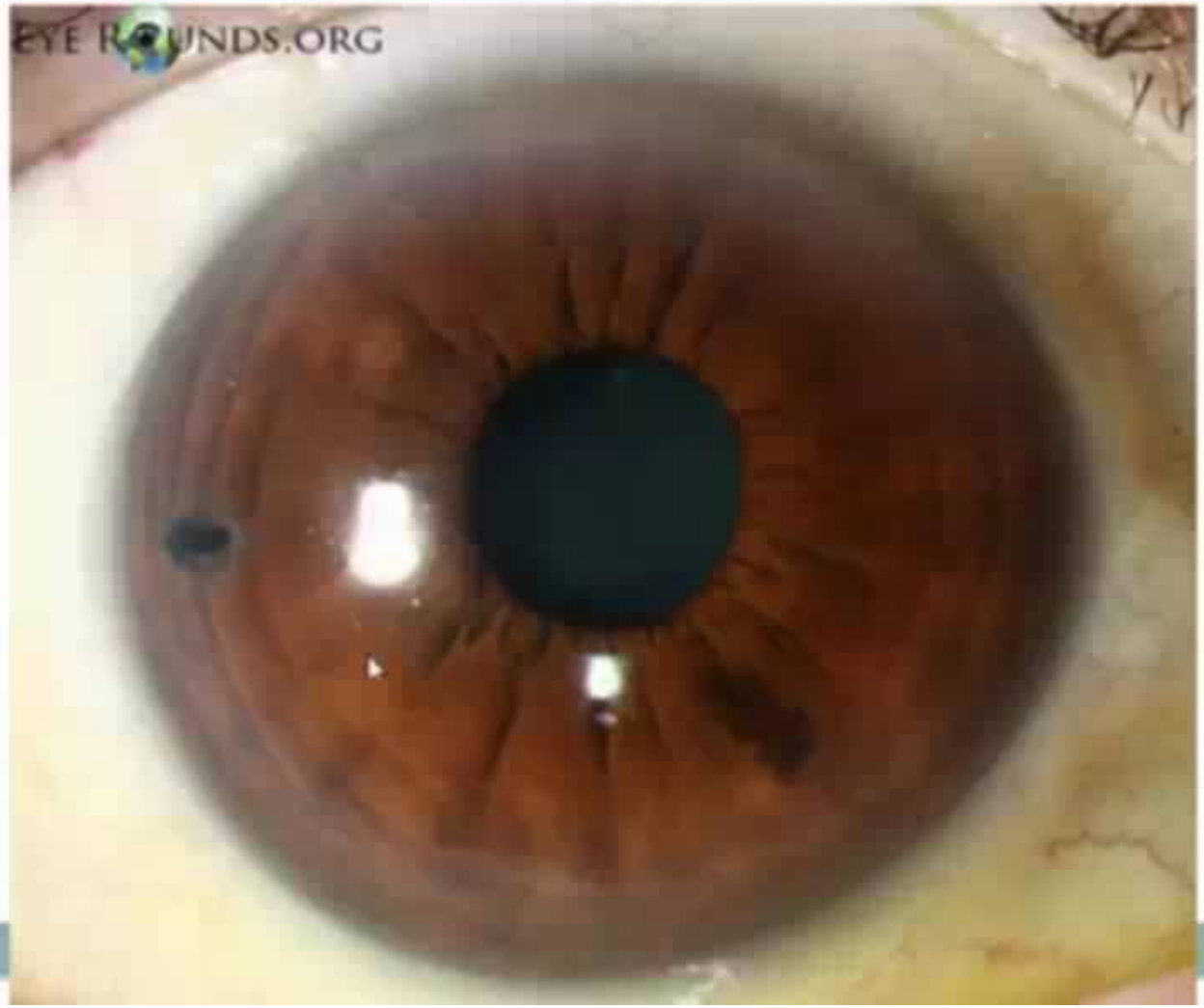

الممسوحة ضوئيا بـ CamScanner

26

- What is findings?
- What is cause?

الممسوحة ضوئيا بـ CamScanner

27

- What is findings?
- What is cause?

الممسوحة ضوئيا بـ CamScanner

Anardia

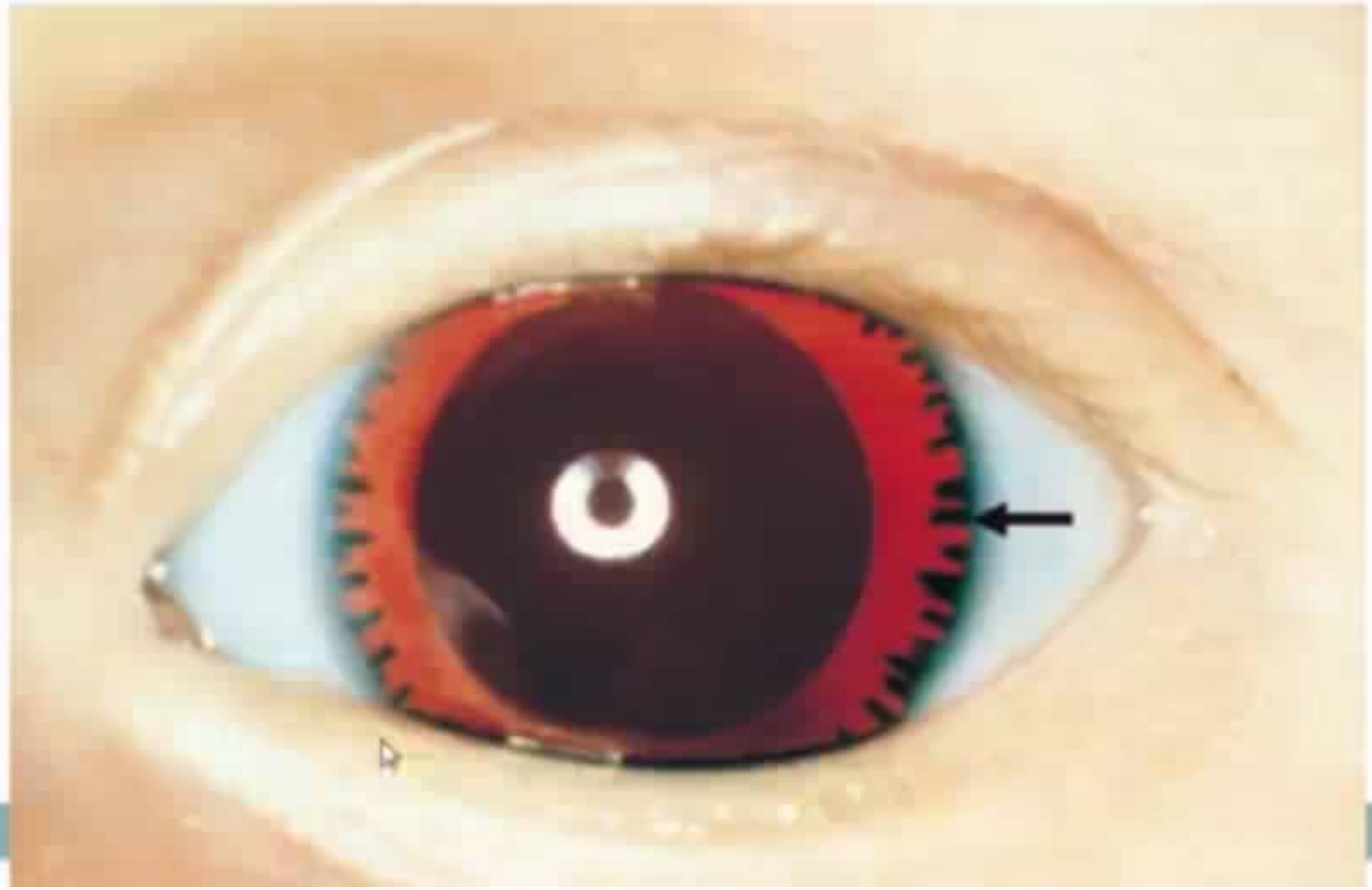

الممسوحة ضوئيا بـ CamScanner

موضوع الدرس : Uveal tract

اليوم : .....

التاريخ : / / ٢٠ م

الموافق : / / ١٤ هـ

① • Rubeoses irides

• ① ischemic central retinal vein occulosion (ischmic CRVO)

② proliferative diabetic retinopathy

③ Intra-ocular tumor ④ chronic Uveitis

② • Rubeoses irides

• neovascular glaucoma

③ • ① Red eye ② Corneal arcus ③ Rubeoses irides

• ① Ischmic CRVO ② Proliferative diabetic retinopathy.

④ Rubeosis iridis may lead to ~~Secondary~~ neovascular glaucoma.

⑤ • ① Ciliary injection ② lid edema ③ Corneal edema

④ keratic precipiates ⑤ miosis, irrgular pupil

⑥ • Anterior Uveitis

• ① Cortison ② Mydriatic and cycloplegic (Atropin)

⑦ • ~~Ant~~ the same answer of 6

⑧ • the same answer of 6

D.T.H

الممسوحة ضوئيا بـ CamScanner

(9) the same answer of 6

(10) • keratic precipaites
• chronic granulomatous as TB , Sarcodosis / toxoplasmosis

(11) (1) Catract (2) glaucoma (3) Anterior Synikia
(4) Posterior Synikia

(12) • irregular pupile
• Posterior Synikia
N.B :- Anterior Synikia → Between Cornea - iris
Posterior Synikia → " Lens - iris

(13) • Behcet's disease
• topical , Systmic Steroid

(14) Def :- is bilateral , granulomatous panuveitis , which may occurs after penetrating ocular trauna or less fequently following intraocular Surgery.

(15) • iris Coloboma
• we should exculd. colobomas that occur in lens and retina , choroid

الممسوحة ضوئيا بـ CamScanner

(16) Aniridia means abscence of iris.

(17) • Heterochromia
• ① Congental Hornor Syndrom ② iris melanoma ...

(18) • pripheral iridectomy
• ① pupillary block glaucoma
② primary closed opene angle glaucoma in prodromal and acute stage.

(19) • YAG Laser

(20) • ① iris atrophy ② pripheral iridotomy ③ mid-dalited pupile
• pripheral iridotomy

(21) • pripheral iridtotomy
• 2-3 mm

(22) • polycoria
• uniocular diplopia

(23) the same answer of 6

الممسوحة ضوئيا بـ CamScanner

24. ① irrgular pupile ② Posterior Synikia
③ Anterior Uveitis ④ Trauma

25. Fuch's Heterochromatic iridocyclitis.
① Heterochromia ② Catract ③ dialted pupil

26. Koeppe nodules
chronic ~~anter~~ granulomatous anterior Uveitis.

27. Multiple iris atrophy
① Acute Congestive glaucoma ② Trauma
③ Iridocyclitis

الممسوحة ضوئيا بـ CamScanner